Interdigitating dendritic cell sarcoma of the liver and lung: a case report with morphohological and immunohistochemical features of tumor

Svjetlana Radović¹*, Mirsad Dorić¹, Hamza Žujo², Ajna Hukić¹, Suada Kuskunović¹, Mirsad Babić¹, Ivana Tomić¹

¹ Institute of Pathology, Medical Faculty, University of Sarajevo, Čekaluša 90, 71000 Sarajevo, Bosnia and Herzegovina. ² Institute of Forensic Medicine, Medical Faculty, University of Sarajevo, Čekaluša 90, 71000 Sarajevo, Bosnia and Herzegovina

ABSTRACT

Interdigitating dendritic cell sarcoma is extremely rare neoplasm that mainly occurs in the lymph nodes. Only 45 cases have been reported in the literature to date.

We report a case of this sarcoma arising from the liver and lung, a previously unreported site for this neoplasm. An 19-year-old girl deteriorated rapidly after artificial abortion and died 4 weeks later. Autopsy showed markedly enlarged liver and lung with numerous nodules up to 0.5 centimeters in diameter. Microscopically, nodules was composed of large pleomorphic cells that were immunohistochemically positive for proteins S-100 and vimentin, some of them expressed positivity to fascin and CD 68, with a rich small CD3 positive T lymphocytic infiltrateite around them.

Based of these findings, the present case was diagnosed as interdigitating dendritic cell sarcoma, a neoplasm that remains a diagnostic and clinical challenge, because it can mimic a wide variety of other malignant tumors and tumor-like lesions.

© 2012 Association of Basic Medical Sciences of FBIH. All rights reserved

IDS sarcomas (SIDS) are even more rare neoplasm

which same as FDS sarcoma appears mostly inside lymph nodes [10]. Up to date literature de-

scribed so far 45 cases of SIDS [11]. Extranodal

KEY WORDS: interdigital dendritic cells, sarcoma, extranodal location.

INTRODUCTION

Accessory immune system contains two categories of cells: antigen-presenting (dendritic cells) and antigenprocessing cells (macrophages). Dendritic cells are heterogeneous group of cells to which we include: Langerhans cells (skin, cervix, vagina, stomach and esophagus), dermal dendrocytes, follicular dendritic cells (FDS) and interdigital dendritic cells (IDS). IDS are primary located in T cell zone of lymphoid tissue (lymph nodes, thymus and lien). According to the WHO classification of hematopoetic and lymphoid tumor tissues, tumors of dendritic cells are classified as "neoplasm of histiocytes and dendritic cells origin", which has a distinct category of dendritic cells neoplasm, which also includes sarcoma IDS [1]. Sarcomas of dendritic cells are very rare. The most often are diagnosed FDS sarcomas in lymph nodes [2], while extranodal location is extremely rare and is found in 1/3 of published cases [3-10].

In 19-year old women, following abortion due to unplanned pregnancy four times curettage was performed due to metrorrhagia, which was believed to be caused by the residua of placental tissue in uterine cavity. Curetment was not submitted to a pathohistological analysis. Patient complained to slackness, fast lost of body weight and high body temperature which was followed in early stage of disease with jaundice development. Routine laboratory finding established anemia and slightly elevated sedimentation. Day before death and four weeks following abortion patient developed melena, which was diagnosed via gastroscopy as ulcer and treated conservatively. Couple of hours following gastroscopy patient became unconscious, developed coma and in the end died.

Submitted: 11 September 2011 / Accepted: 25 February 2012

Bosn J Basic Med Sci 2012; 12 (3): 203-206

localization of neoplasm is recorded in duodenum, spleen, thyroid, breast, palpebra, tibia, salivary glands, testicle [11-19]. In this paper we described clinical and pathological characteristics of a case of extranodal localization of SIDS in liver and lungs, entity that clinically was not recognized and had fast and fatal outcome.

CASE REPORT

In 19-year old women, following abortion due to unplanned

^{*} Corresponding author: Svjetlana Radović, Institute of Pathology, Medical Faculty, University of Sarajevo, Čekaluša 90, 71000 Sarajevo, Bosnia and Herzegovina Phone: +387 33 666 964; Fax: +387 33 666 964 e-mail:svjetlana.radovic@mf.unsa.ba

Autopsy findings

Liver was extremely enlarged. Lower liver edge reached upper pelvic edge. In liver and in the lungs numerous grayish-white nodules diameter to 5 mm surrounded with hyperemic zone were found. Bilaterally in lungs in lower lobes a single area without air, dark red color, on cut surface triangle shape with the tip of the triangle directed toward hilus and base to the surface of lungs. Below pleura and also in lung parenchyma numerous areas of infiltration with blood. Renal capsule was easy to remove, the surface was smooth. Renal cortex was widened and unclear picture. The brain was extremely swollen. Dark red blood clots were found in uterine cavity. Prominent cyanosis was found in other tissues and organs.

Pathological findings

Microscopic examination of liver tissue revealed that tissue structure was impaired with infiltrate of atypical cells places among sinusoids (Figure1A.), while in portal area and acini, tumor cells there are foci in form of larger and bigger aggregates (Figure 1B.). Inside acini tumor aggregates did not demonstrate zonal predilection. Atypical cells were of very polymorphic shape and size, abundant cytoplasm, round and oval nuclei, among them there were multinuclear giant cells and those with eccentric lobulated and deeply notched nuclei, with small invisible nucleoli (Figure 1A.). Numeorus pathological mitoses are visible (do 10/10 HPF). Aggregates of neoplastic cells are surrounded with reactive cells, lymphocytes, monoand multinuclear histiocytes, plasma cells, and scant polymorphonuclear leukocytes. Surrounding hepatocytes demonstrate reactive changes. Liver tissue was distorted in site of nodular aggregates. Hyperemia was observed in lungs with accentuated capillary thrombosis and focally hemorrhagic

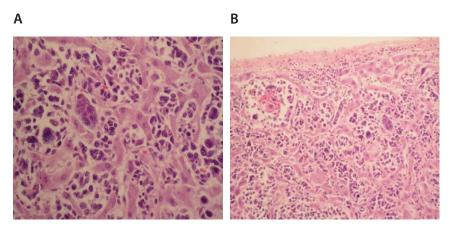

FIGURE 1. Tumor cells in liver sinusoids (A.; HE, 250X) and in form of aggregates in acini (B; HE, 125X).

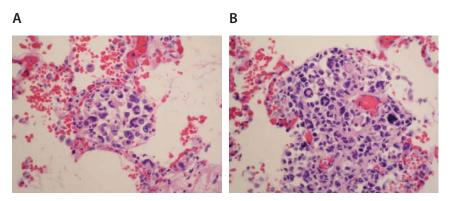

FIGURE 2. Noticeable hyperemia and focal hemorrhagic infiltration (A; HE,125X), as well as aggregates of tumor cells in lung interstitium (B; 250X).

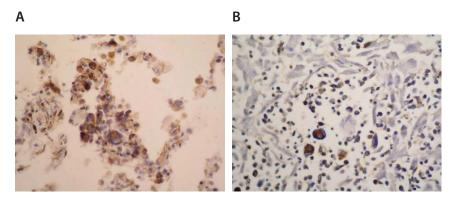

FIGURE 3. Immunohistochemical expression of protein S-100 in tumor cells of lung (A;125X) and liver (B;125X).

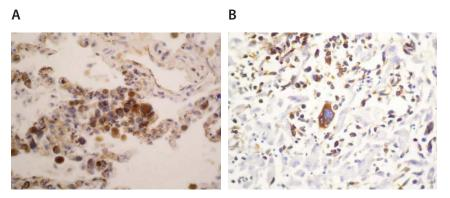

FIGURE 4. Immunohistochemical expression of vimentin in tumor cells of lung (A; 125X) and liver (B; 125X).

204Bosn J Basic Med Sci 2012; 12 (3): 204-206

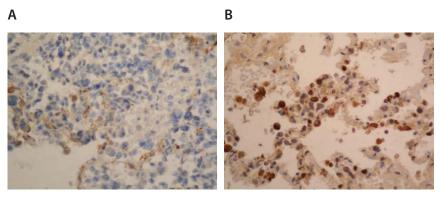

FIGURE 5. Immunohistochemical expression of fascin in tumor cells of liver (A; 125X) and lung (B; 125X).

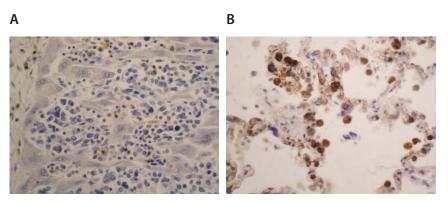

FIGURE 6. Immunohistochemical expression of CD 68 in tumor cells of liver (A;125X). and lung (B; 125X).

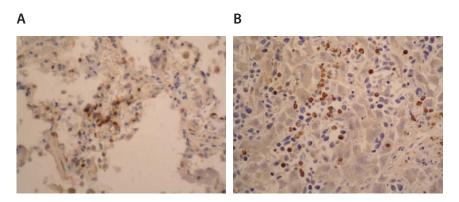

FIGURE 7. CD3 positive T lymphocytes in background of tumor cells in lung (A; IH, 125X) and liver (B; IH, 125X).

infiltration of parenchyma (Figure 2A.). In both lower lobes, macroscopically observed area of hemorrhagic infarction was confirmed microscopically. Below pleura and focally in interstitium visible nodular aggregates of atypical cells with identical morphology (Figure 2B.) same as those described in liver. Acute tubular necrosis was found in kidneys. In other tissues besides hyperemia areas of focal hemorrhagic infiltration are found. Lymph nodes are not affected the tumor process. The endometrium has only basal layer which is moderately infiltrated by lymphocytes, histiocytes, plasma cells and eosinophils. Endocervix was chronically inflamed.

Immunohistochemical findings

Imunochistochemically, tumor cells demonstrated strong, uniform expression of S-100 protein (Figure 3.) andi vimentin (Figure 4.), focal positivity to fascin (Figure 5.) and CD 68 (Figure 6.), while they were negative to CD15, CD30, CD45RO, CD43, CD23, CD21, CK116, PLAP, ALK, HMB45, EMA, CD20, CD79a, Cyclin D1, lysosim, actin and desmin. Surrounding tumor cells there was variable number of small CD3 positive T lymfocites (Figure 7.).

DISCUSSION

Our case presents primary localization of SIDS in lungs and liver, form that so far has not been presented in literature. The disease developed in 19 female patient developed without any symptoms and they appeared for the first time during her last month of life and overlapping with period following abortion. SIDS is diagnosed post mortem, following autopsy, based on morphological and immunohistochemical finding of tumor tissue. Interdigitating dendritic cells sarcoma is a very rare neoplasm of antigen presenting cells. So far 45 cases of SIDS has been published worldwide. Mostly it was a nodal localization of the tumor in cervical lymph nodes with secondary spread to other tissues and organs (bone marrow, bones, lien, liver, lings, ovary and skin). The disease was rarely accompanied with appearance of systemic symptoms

(loss of body weight, increased body temperature and/or anemia). Most often it develops asymptomatically. Most of the patients were adults (age range was 6-87), more often male gender (M: F=1,5:1), average survival period to 15 months following diagnosis [12]. The disease was of unknown etiology [10]. There were couple of cases of close sarcoma of follicular dendritic cells there was and infections with EBV or HHV- 8 [10]. Extranodal localization of SIDS was described in 1/3 of cases [12]. The optimal therapy for this malignant disease (radiotherapy or standard chemotherapy) still has not been determined due to small number of diagnosed cases and on

Bosn J Basic Med Sci 2012; 12 (3): 205-206

the other hand to relatively fast lethal outcome which does not leave enough time for diagnosis and study of the disease.

CONCLUSION

Above described case is interesting for three reasons. First of all, SIDS is a very rare neoplasm. Second one, coincidence of abortion and primary disease. And in the end, according to our knowledge this is the first published case of primary localization of the SIDS in lungs and liver.

DECLARATION OF INTEREST

The authors declare no conflict of interest.

REFERENCES

- [1] Lim MS. Commentary on the WHO 2008 classification of neoplasms arising from histiocytic and other accessory cells. J Hematop. 2009; 2(2): 75-76.
- [2] Back W, Grobholz R, Riedel F. Follicular dendritic cell tumour: a rare but characteristic neoplasia. Int J Pathol 2004; 3 (1):
- [3] Hollowood K, Stamp G, Zouvani I, Fleteher CD. Extranodal follicular dendritic cell gastrointestinal tract. Morphologic, immunohistochemical and utrastructural analysis. Am J Clin Pathol 1995;103:90-97.
- [4] Shek TW, Liu CL, Peh WC, Fan ST, Ng IO. Intra-abdominal follicular dendritic cel tumor in need of recognation. Histopathology 1998;33:465-470.
- [5] Chang KC, Jin YT, Chen FF, Su JJ. Follicular dendritic cell sarcoma of the colon. Histopathology 2001;38:25-29.
- [6] Dominwu-Malagon H, Cano-Valdez AM, Mosqueda-Taylor A, Hes O. Folliculardendritic cell sarcoma of the pharyngeal region: histologic, cytologic, immunohistochemical, and ultrastructural study of three cases. Ann Diagn Pathol 2004; 8(6): 325-332.
- [7] Pruneri G, Masullo M, Renne G, Taccagni G, Manzotti M, Luini A, at al. Follicular dendritic cell sarcoma of the breast. Virchows Arch 2002;441(2):194-199.

- [8] Youene KY, Waugh MS. Extranodal follicular cell sarcoma. Arch Pathol Lab Med 2008;132(10):1683-1687
- [9] Boddle DA, RoJ Y, Yoon GS, Yong YWH, Ayala AGA, Ordonez NG. Extranodal follicular dendritic cell sarcoma of the head and neck region: three new cases, with review of the literature. Mod Pathol 2002; 15(1): 50-58.
- [10] Bai LY, Kwang WK, Chiang IP, Chen PM. Follicular dendritic cell tumor of the liver associated with Epstein_Barr virus. Jap J Clin Onc 2006; 36(4): 249-253.
- [11] Gaertner EM, Tsokos M, Derringer GA, Neuhauser TS, Arciero C, Andriko JA. Interdigitating dendritic cell sarcoma: a report of four cases and review of the literature. J Clin Pathol 2001;115 (4): 589-597.
- [12] Boldin I, Brix-Grunvald G, Scarpatteti MM, Beham-Schmid C, Klein A. Interdigitating dendritic cell sarcoma of the eyelid with a rapidly fatal course. Arch Ophtalmol 2008; 126(5): 738-740.
- [13] Kanaan H, Al-Maghrabi J, Linjawi A, Al-Abbassi A, Dandan A, Haider AR. Interdigitating dendritic cell sarcoma of the duodenum with rapidly fatal course: a case report and review of the literature. Arch Pathol Lab Med 2006;130(2):205-208.
- [14] Kawachi K, Nakatani Y, Inayama Y, Kawano N, Toda N, Misugi K. Interdigitating dendritic cell sarcoma of the spleen: report of a case with a review of the literature. Am J Surg Pathol 2002;26(4):530-537.
- [15] Sharma M, Ahsan F, Ah-See KW, McKean ME, Kain R, Chapman AD. Interdigitating dendritic cell sarcoma of the parotid gland. J Laryngol Otol. 2006;120(3):244-6.
- [16] Uluoğlu O, Akyürek N, Uner A, Coşkun U, Ozdemir A, Gökçora N. Interdigitating dendritic cell tumor with breast and cervical lymphnode involvement: a case report and review of the literature. Virchows Arch. 2005; 446(5):546-554.
- [17] Adam Z, Pour L, Veselý K, Krejci M, Fakan F, Hofstädter F. et al. Interdigitating dendritic cell sarcoma of the leg. Onkologie 2009; 32: 364-465.
- [18] Barwell N, Howatson R, Jackson R, Johnson A, Jarrett RF, Cook G. Interdigitating dendritic cell sarcoma of salivary gland associated lymphoid tissue not associated with HHV-8 of EBV infection. J Clin Pathol 2004; 57:87-89.
- [19] Luk IS, Shek TW, Tang VW, et al. Interdigitating dendritic cell tumor of the testis: a ovel testicular spindle cell neoplasma. Am J Surg Pathol 1999; 23: 1141-1148.

206 Bosn J Basic Med Sci 2012; 12 (3): 206-206